

Case Report

Atretic Cephalocele — An Uncommon Cause of Cystic Scalp Mass

Siong Lung WONG, Huang Ling Law, Suzet TAN

Submitted: 16 Aug 2009

Accepted: 17 Sep 2009

Faculty of Medicine and Health Sciences, Universiti Malaysia Sarawak, Lot 77, Seksyen 22, KTL D, Jalan Tun Ahmad Zaidi Adruce, 93150 Kuching, Sarawak, Malaysia

Abstract

A 6 year-old girl presented with a midline parietal scalp swelling that had been gradually enlarging since birth. Magnetic resonance imaging revealed communication of the cyst with the subarachnoid space through a calvarial defect, with concomitant findings of vertically positioned straight venous sinus and subependymal grey matter heterotopia. A diagnosis of atretic cephalocele was thus made based on these classical imaging findings.

Keywords: : cysts, encephalocele, scalp, magnetic resonance imaging, medical sciences

Introduction

Lumps and bumps in the scalp of a child are common presentations and may be difficult to diagnose because the differential diagnoses are very broad. Clinical examination alone is often inadequate for a final diagnosis. A good imaging strategy is required for proper diagnosis, particularly in cases with intracranial association. The possible causes of scalp lumps and bumps in a child include encephalocele, lipoma, sebaceous cyst, inclusion cyst, sinus pericranii, vascular lesion (e.g., haemangioma), tumours (e.g., Langerhans cell histiocytosis, fibrosarcoma, rhabdomyosarcoma, and metastatic disease), bone and soft tissue infection, and traumatic lesions (1). An accurate diagnosis is imperative in every case as it bears significant therapeutic implications.

Case Report

A 6 year-old girl with uneventful antenatal history presented with a painless midline scalp swelling over the parietal region starting in early infancy, with slow progressive enlargement of the swelling over the years. The parents expressed concern as the child had recently developed the habit of scratching the swelling, resulting in localised eczema. The child was otherwise asymptomatic with normal developmental milestones. There was no report of seizures.

Physical examination showed a midline scalp mass that was cystic and non-mobile, measuring 3 x 4 cm in diameter (Figure 1). The scalp skin



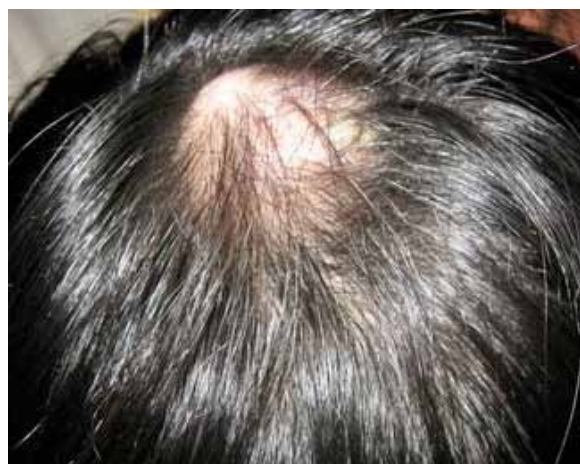

Figure 1: A midline scalp mass.

showed mild eczema and no discolouration. The hair overlying the swelling appeared sparse. The swelling was non-pulsatile and non-reducible. There was no bruit heard.

Magnetic resonance imaging (MRI) revealed a parietal scalp cyst measuring 2.5 x 2.5 x 2 cm. There was a narrow cerebrospinal fluid (CSF) tract that connected the base of the cyst to the prominent posterior interhemispheric fissure through a small midline calvarial defect (Figure 2). No cerebral tissue was noted within the cyst. The straight venous sinus was nearly vertical in position and was observed just anterior to the CSF tract connecting the intracranial subarachnoid space to the scalp cyst. There was prominence of the superior cerebellar cistern and the cisterna magna. At the base of the scalp cyst, there was varicosity that drained into the superior sagittal

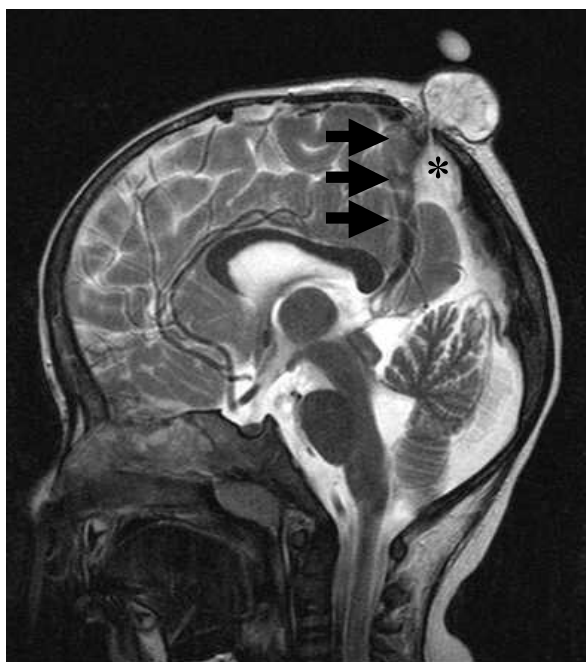

Figure 2: Midsagittal T2WI section showing the parietal scalp cephalocele with communication with the prominent posterior interhemispheric fissure (*) through a small midline calvarial defect. Vertical orientation of the straight venous sinus (arrows), prominent superior cerebellar cistern and cisterna magna were also observed.

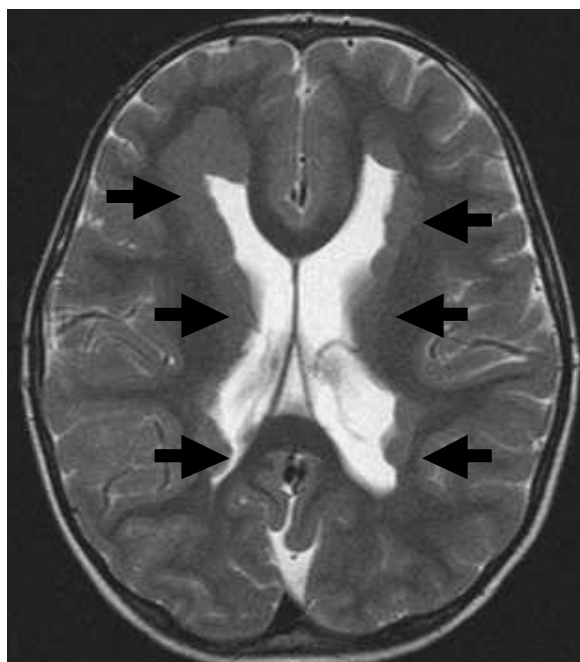

Figure 3: Axial T2WI section showing nodular subependymal grey matter heterotopia (arrows) along the lateral margin of the lateral ventricles.

venous sinus. Nodular subependymal grey matter heterotopia was noted along the lateral margin of the lateral ventricles (Figure 3). Midline structures, particularly the corpus callosum, were normal. Patient had the scalp cyst removed by the neurosurgeon and had an uneventful recovery thereafter.

Discussion

Atretic cephaloceles are small, skin-covered, subscalp lesions that contain meninges, neural rests, and glial rests. They are also known as atypical or rudimentary meningoceles, meningeal heterotopias, and meningoceles manqué. The development of atretic cephalocele has not been clearly elucidated. Atretic cephaloceles probably represent a manifestation of defects in closure of part of the neural tube (2). All previous reports of atretic cephalocele have been due to sporadic causes, with the exception of one series that reported three siblings having the same clinical

diagnosis without any syndromic association (3).

There is a wide range of clinical presentations of patients with atretic cephaloceles. A child may be normal with regard to neurodevelopmental milestones, or may have severe mental retardation if the atretic cephalocele is associated with severe intracranial anomalies, such as malformations of cortical development, Walker-Warburg syndrome, or ventriculomegaly (4). On examination, a small scalp nodule is palpable and generally covered with hairless scalp. In some cases, the cranial defect may be palpable.

MRI is the best imaging modality to depict this entity. Upon imaging, an atretic cephalocele presents as a subscalp cyst with an associated calvarial defect at the vertex. Persistent vertical embryonic positioning of the straight sinus is seen in a majority of cases (4). There may be associated intracranial abnormalities, such as grey matter heterotopia, Walker-Warburg syndrome (with characteristic lissencephaly, hypoplasia of the metencephalon, and moderate to marked ventricular enlargement), lobar holoprosencephaly, Dandy-Walker syndrome, hypogenesis of the corpus callosum, extra-axial cysts, microphthalmia, and retro-ocular cysts (4,5).

The prognosis of atretic cephalocele is generally good. Of the reported cases, only one

case, which was associated with severe intracranial abnormalities (i.e., moderate hydrocephalus, lissencephaly, and metencephalic hypoplasia), showed profound psychomotor delay; the patient died at 3 years of age (4). Other reports of atretic cephalocele, even with associated with grey matter heterotopia, showed normal development as per the case presented herein. The treatment is surgical excision of the cyst and oversewing of the tract formed by the dura (5).

Acknowledgements

The authors wish to thank Mr Jensen and Mr Dennis, MRI radiographers at Sarawak General Hospital, for their technical assistance in writing this case report.

Authors' contributions

Conception and design, collection and assembly of data, analysis and interpretation of data, drafting of article, final approval of the article: SLW
Provision of study materials or patients: HLL
Administrative, technical, and logical support: ST

Correspondence

Dr Wong Siong Lung
MD (UKM), MMed (Radiology, UKM)
Faculty of Medicine and Health Sciences
Universiti Malaysia Sarawak
Lot 77, Seksyen 22, KTL D
Jalan Tun Ahmad Zaidi Adruce
93150 Kuching
Sarawak, Malaysia
Tel: +6082-416 550
Fax: +6082-422 564
Email: slwong@fmhs.unimas.my

References

1. Morón FE, Morriss MC, Jones JJ, Hunter JV. Lumps and bumps on the head in children: Use of CT and MR Imaging in solving the clinical diagnostic dilemma. *RadioGraphics*. 2004;**24**(6):1655–1674.
2. Atlas SW, editor. MRI of the Brain and Spine [CD-ROM]. 3rd ed. Philadelphia: Lippincott Williams & Wilkins, 2003.
3. Martinez-Lage JF, Martinez Robledo A, Poza M, Sola J. Familial occurrence of atretic cephaloceles. *Pediatr*

Neurosurg. 1996;**25**(5):260–264.

4. Patterson RJ, Egelhoff JC, Crone KR, Ball WS Jr. Atretic parietal cephaloceles revisited: An enlarging clinical and imaging spectrum? *AJNR Am J Neuroradiol*. 1998;**19**(4):791–795.
5. Saatci I, Yelgec S, Aydin K, Akalan N. An atretic parietal cephalocele associated with multiple intracranial and eye anomalies. *Neuroradiology*. 1998;**40**(12):812–815.